## **Anatomy Lab 1**

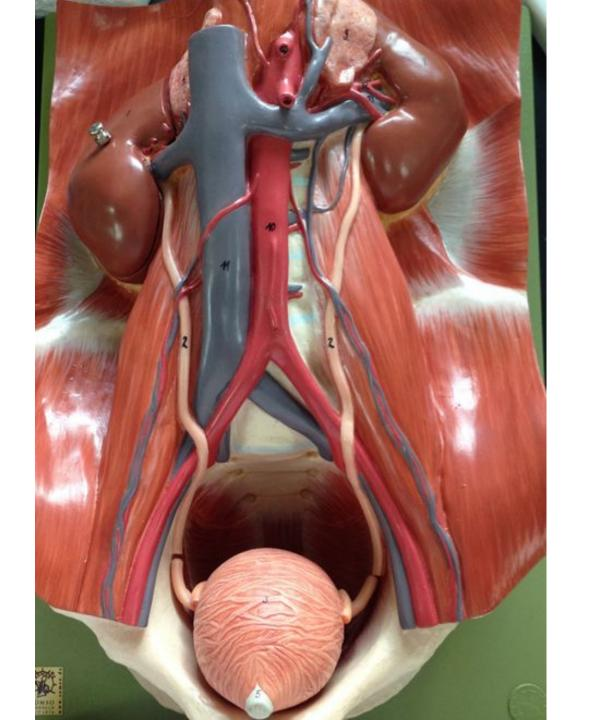

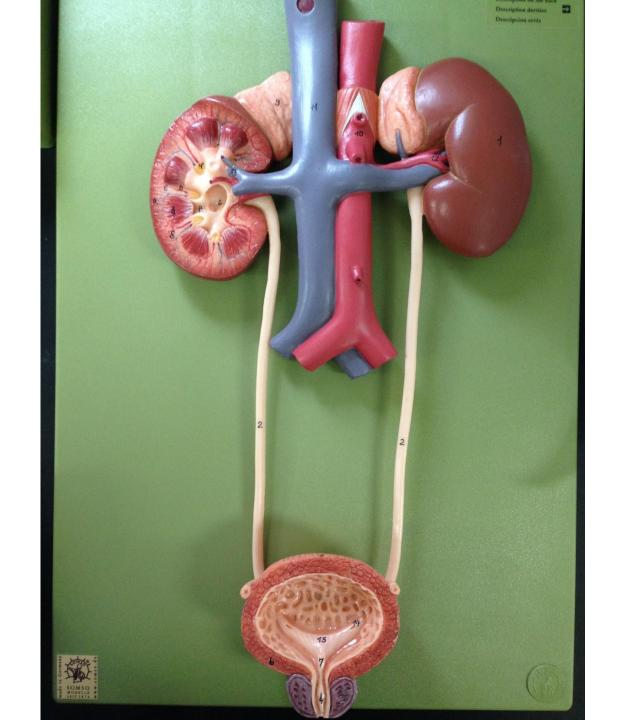

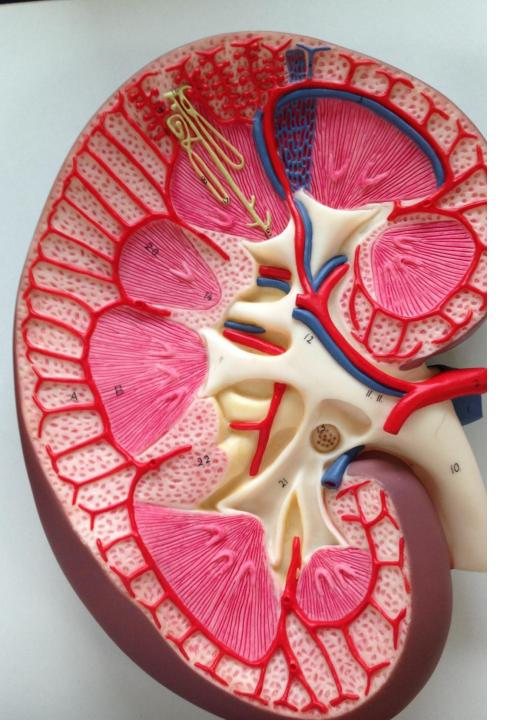

**Internal Anatomy of the Kidneys** 

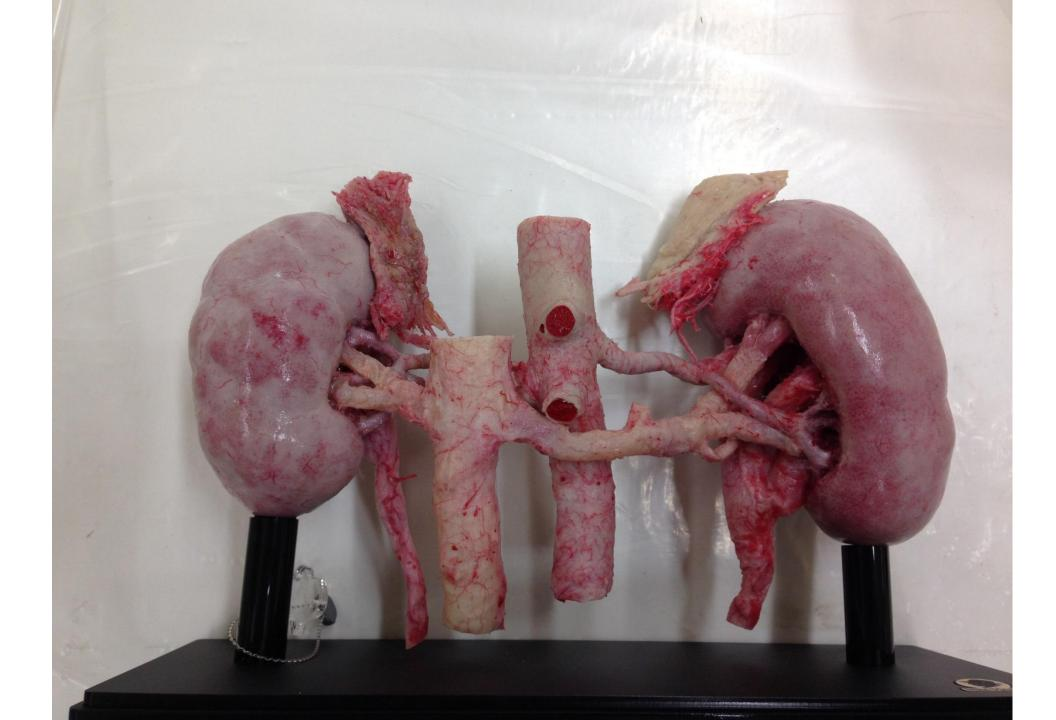

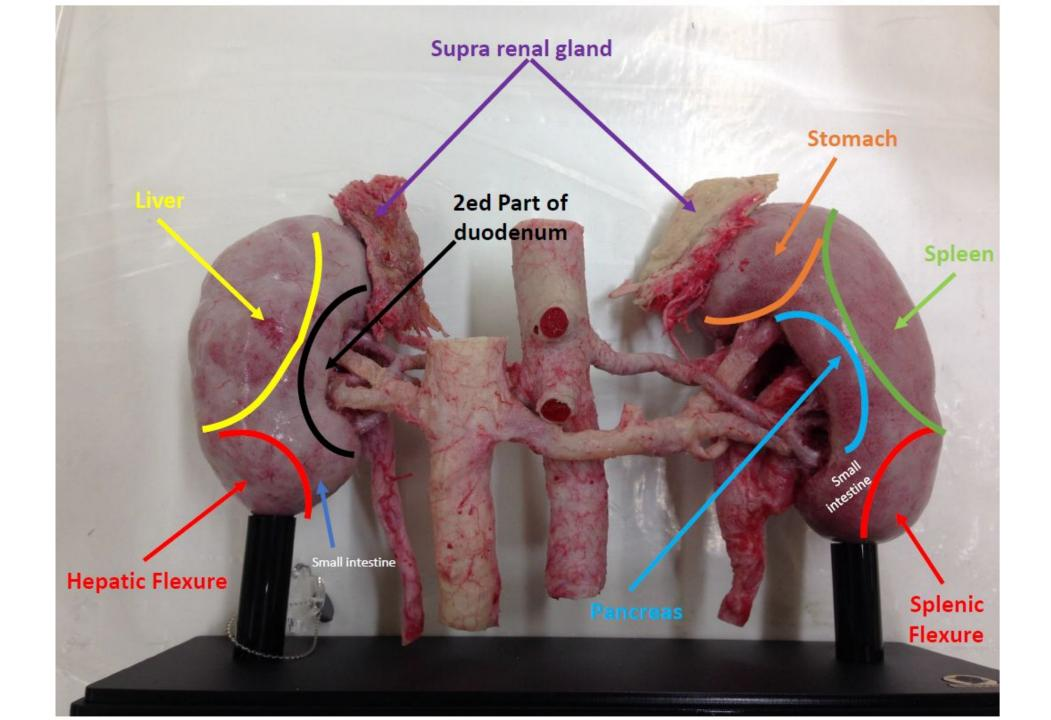

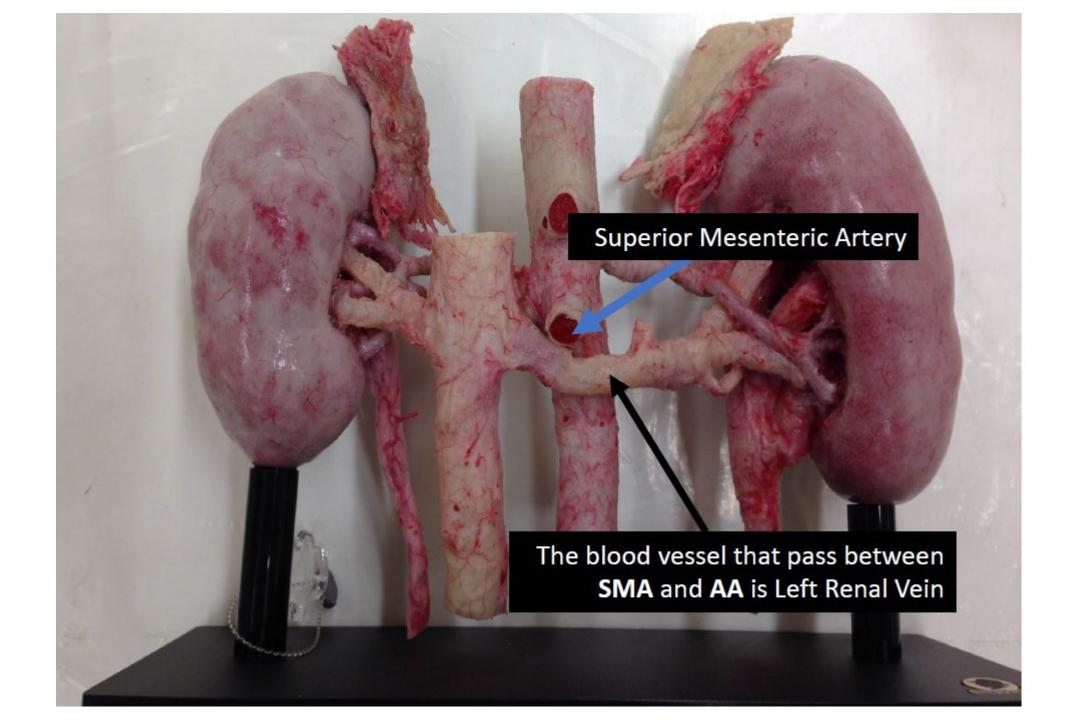

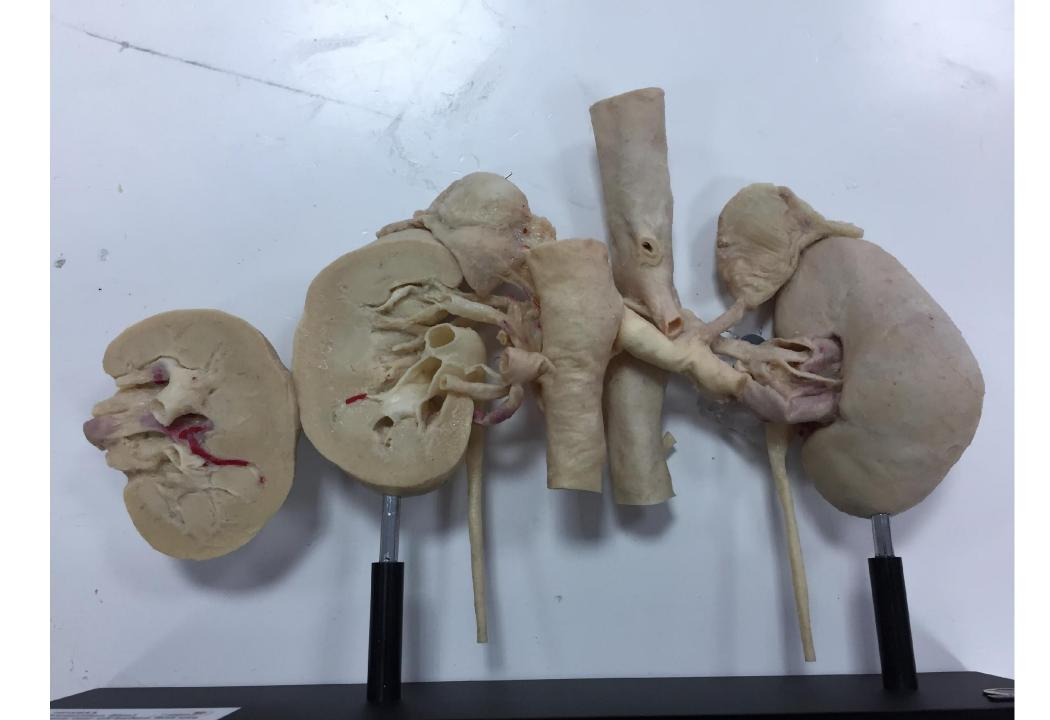

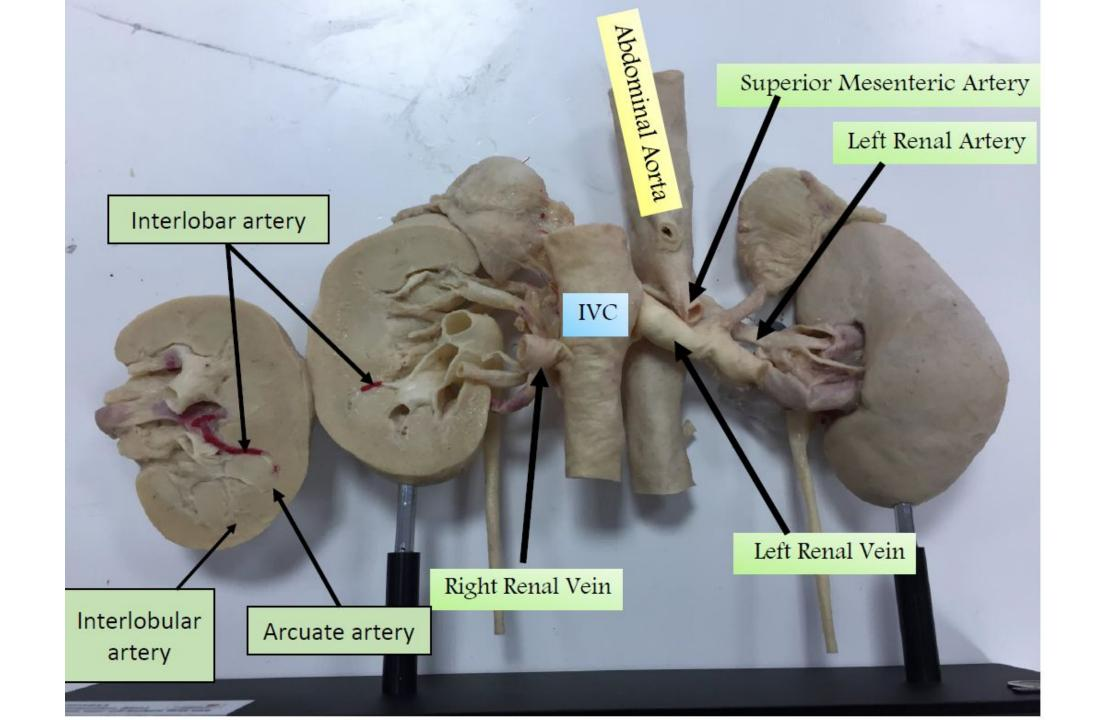

# Kidneys: Posterior view

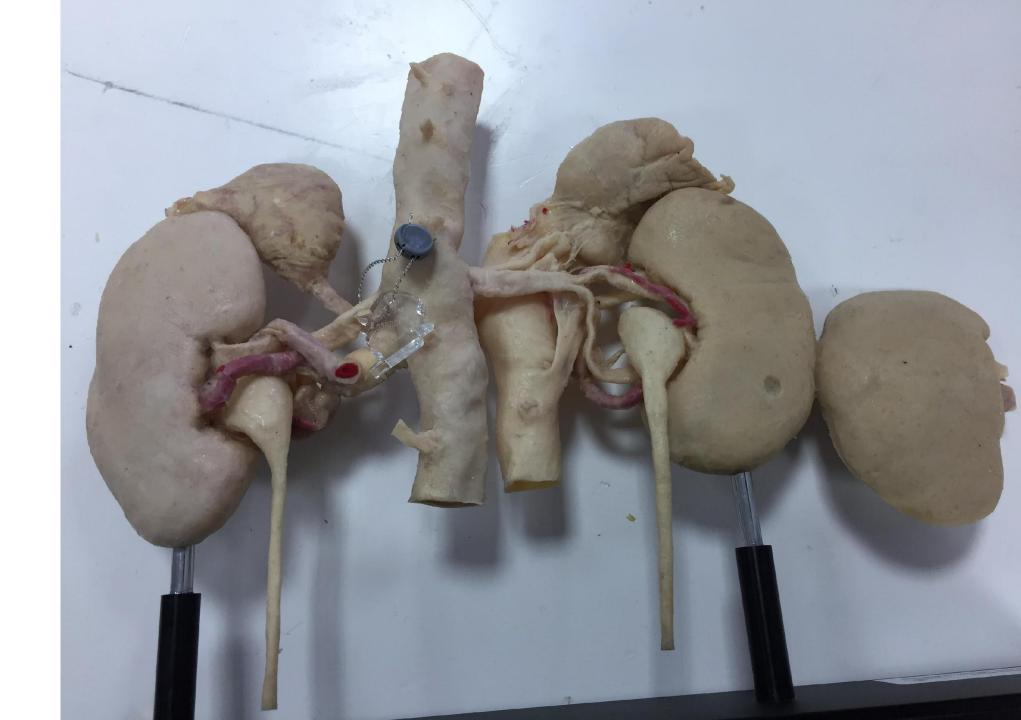

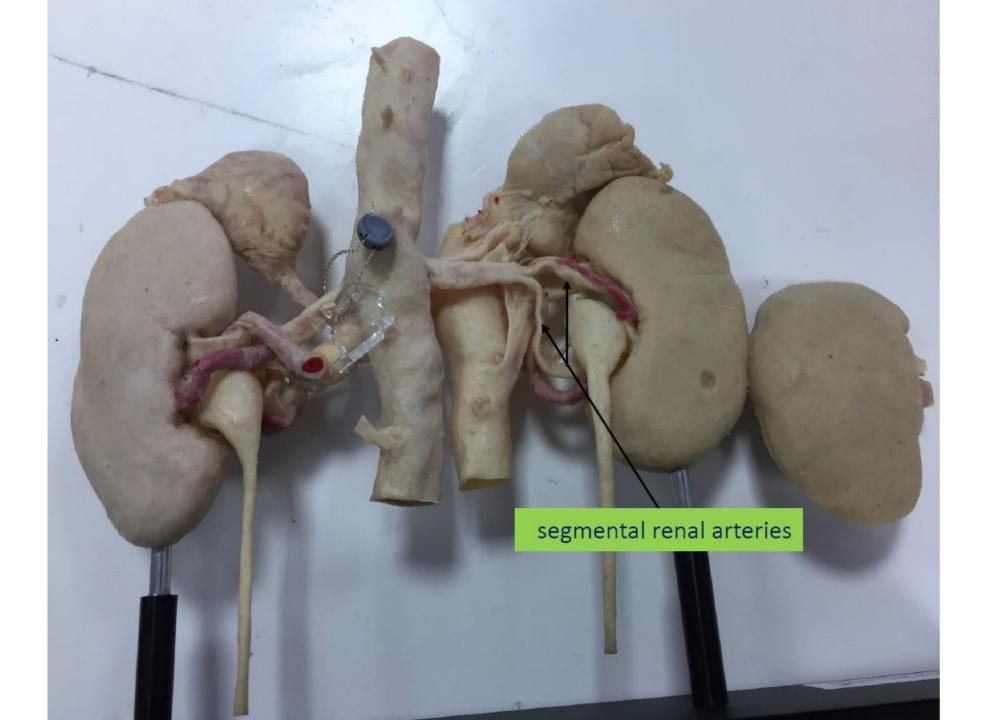

#### **Constrictions of the ureters**

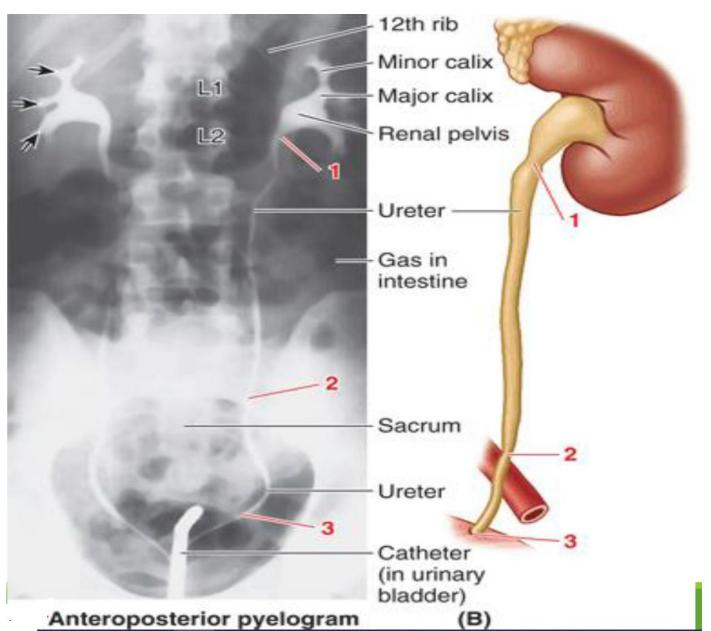

Female Pelvis: Midsagittal section

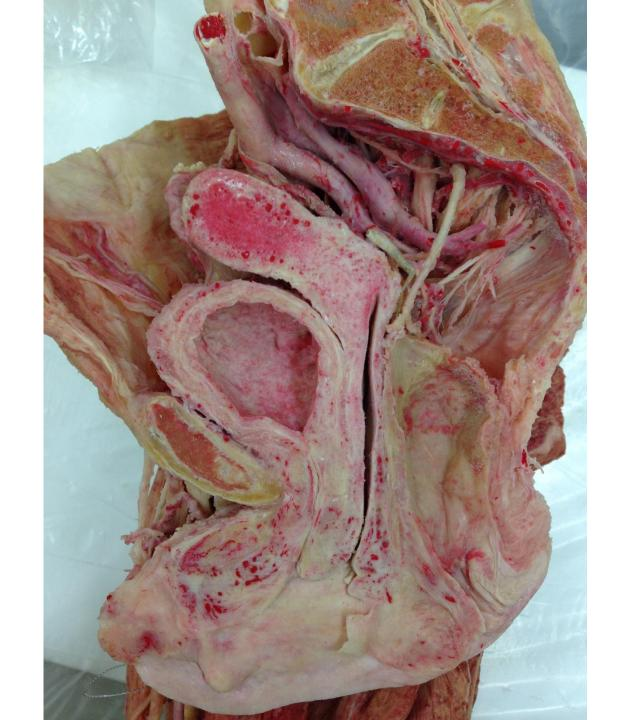

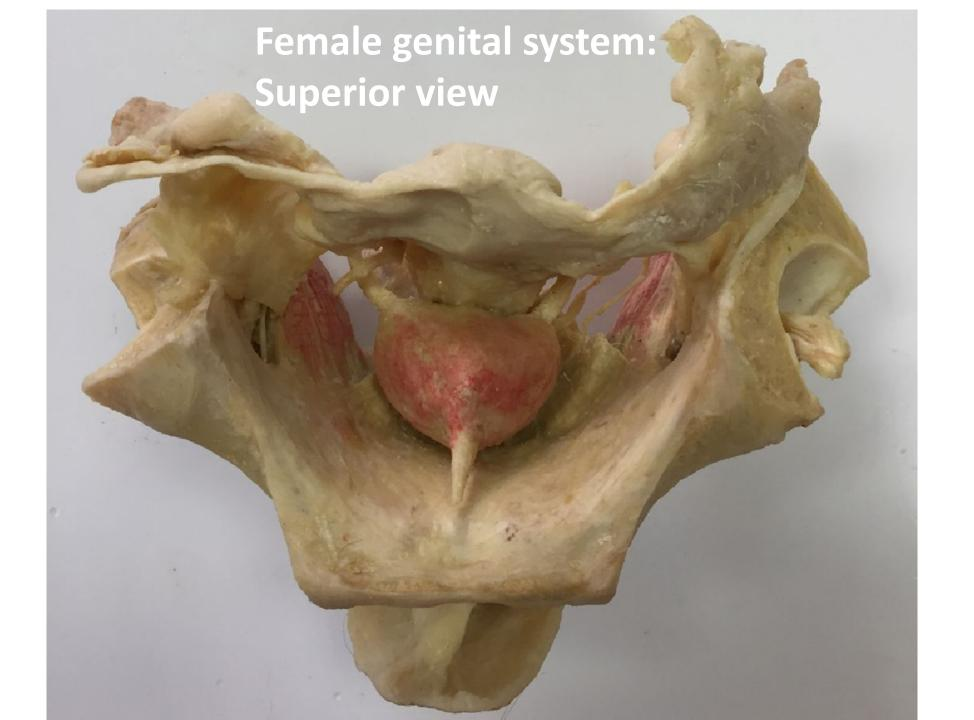

remale benital system:

Retion lieu

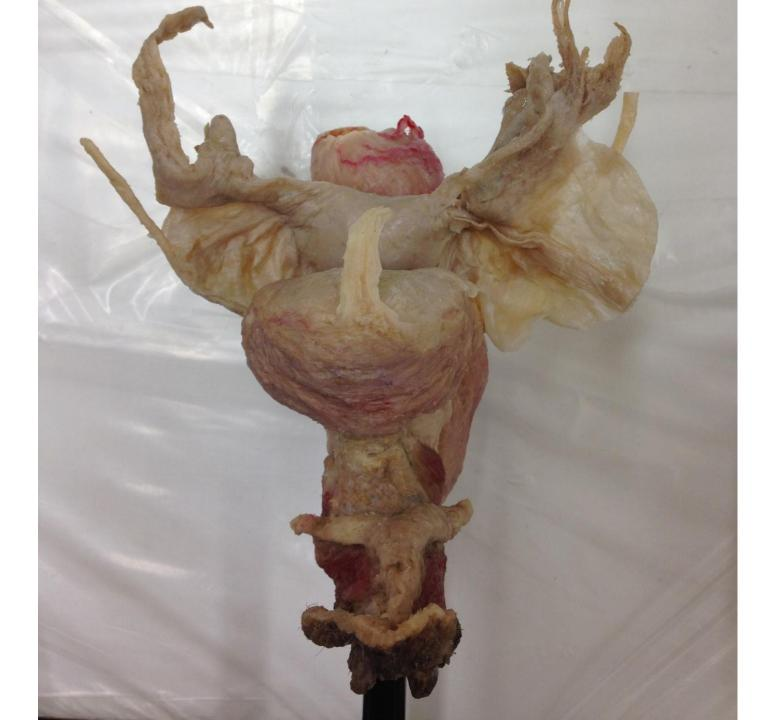

## Male Pelvis: Midsagittal section

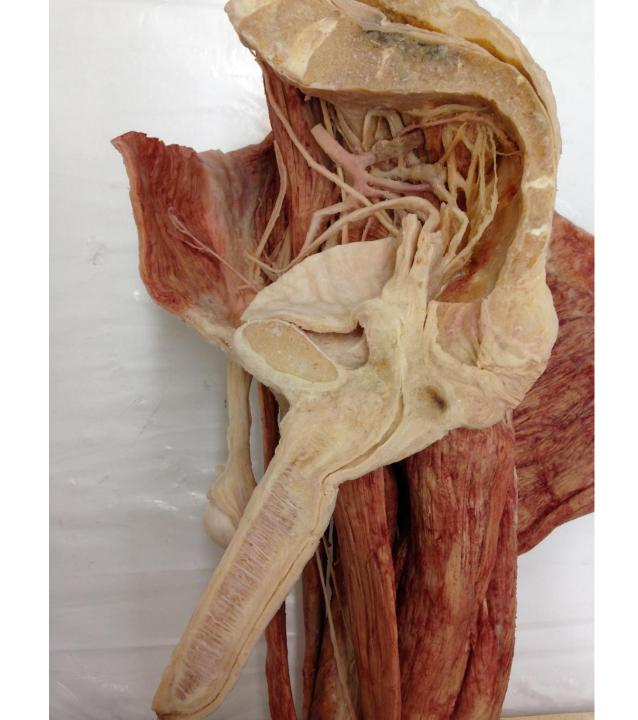

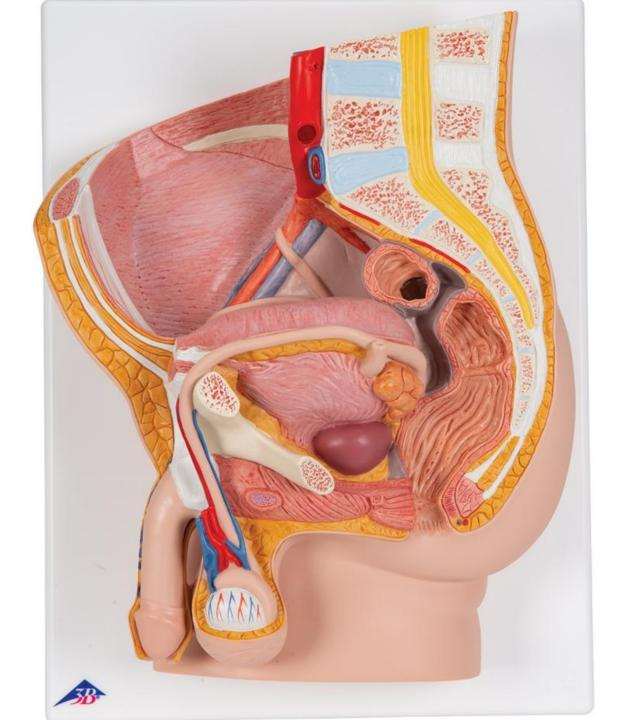

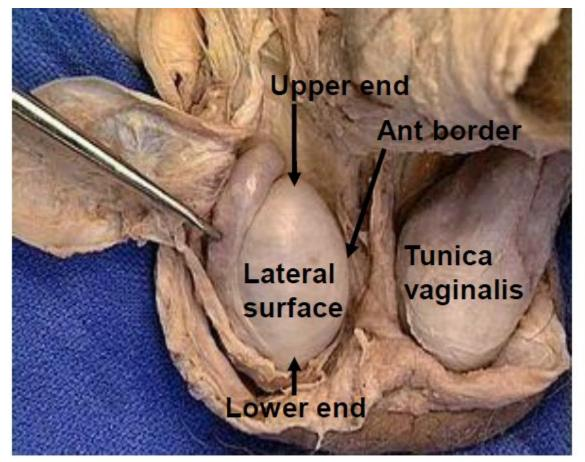

Lateral view of right testis

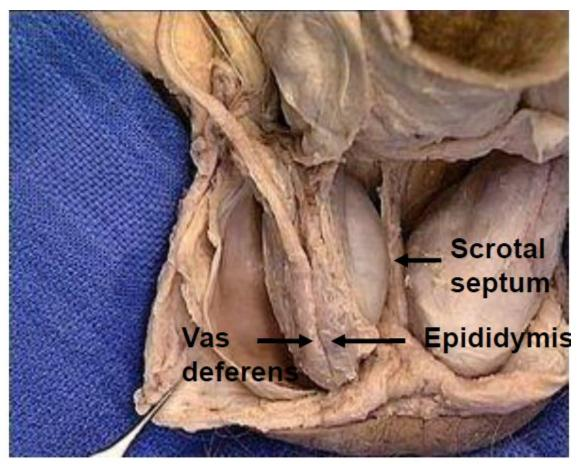

Posterior view of right testis

### Male genital system: Lateral view

