Initial throw unable to compress tissue FLASH needed



Hemostat is opened "flashing"



4 throws complete with hemostat "flashed"



Knot complete hemostat now closed



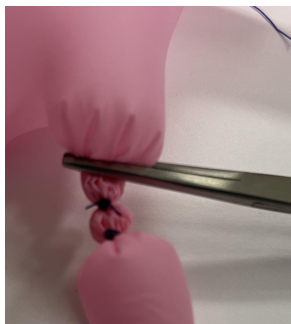

We recommend 2 ligatures for new surgeons :)



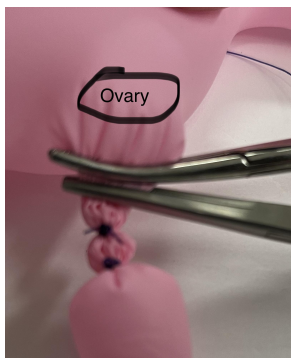

Placement of the second hemostat above the first, its curve facing up, allows for an easy guide for the blade to incise between the 2 clamps.