Label the Digestive System



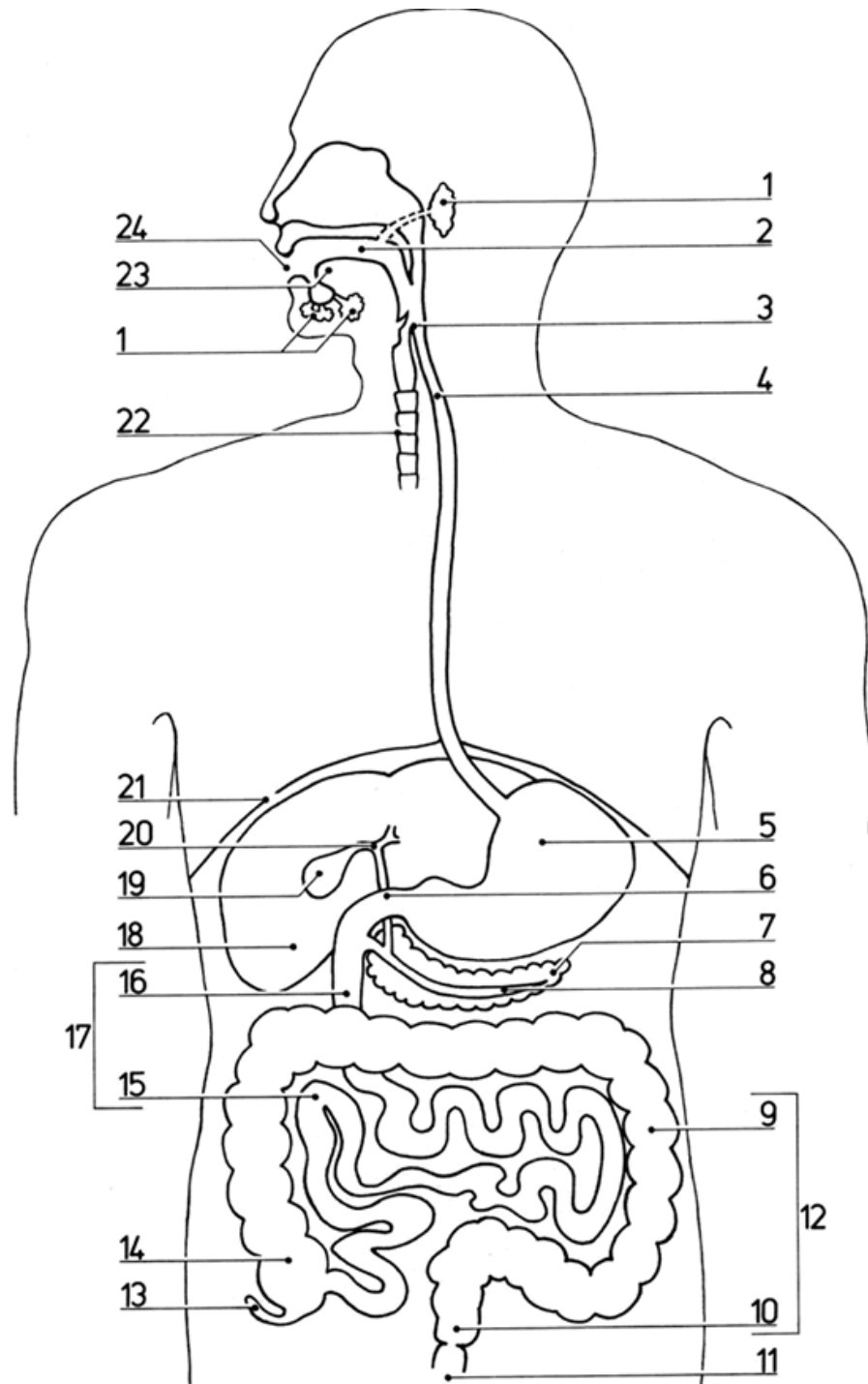

bile duct	epiglottis	cecum	esophagus	duodenum
colon	anus	salivary glands	diaphragm	mouth
pancreas	pyloric sphincter	stomach	large intestine	jejunum
pancreatic duct	pharynx	rectum	liver	tongue
gallbladder	appendix	ileum	trachea	

