

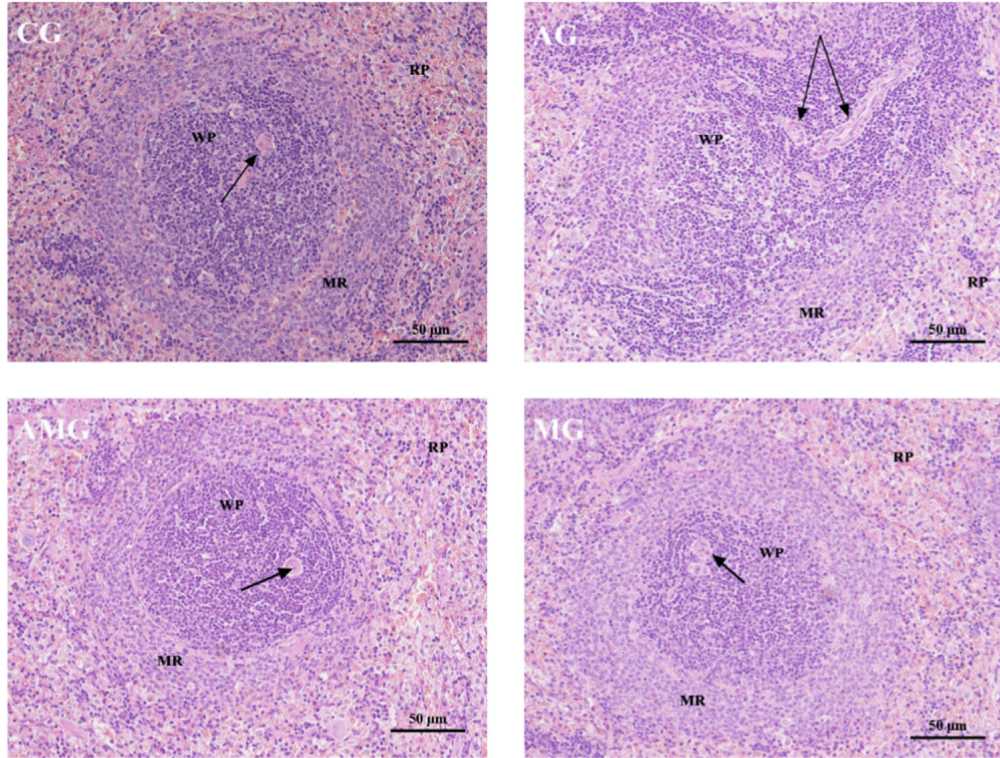


Fig. 1. MT alleviates AlCl_3 -induced spleen injury (HE, magnification: $200\times$). WP, white pulp; RP, red pulp; MR, marginal region; black arrow splenic arterioles. CG control group, AG AlCl_3 group, AMG AlCl_3 + MT group and MG MT group.