## Bones of the Pelvis (Posterior view)

## The Skeletal System

Identify the Bones:



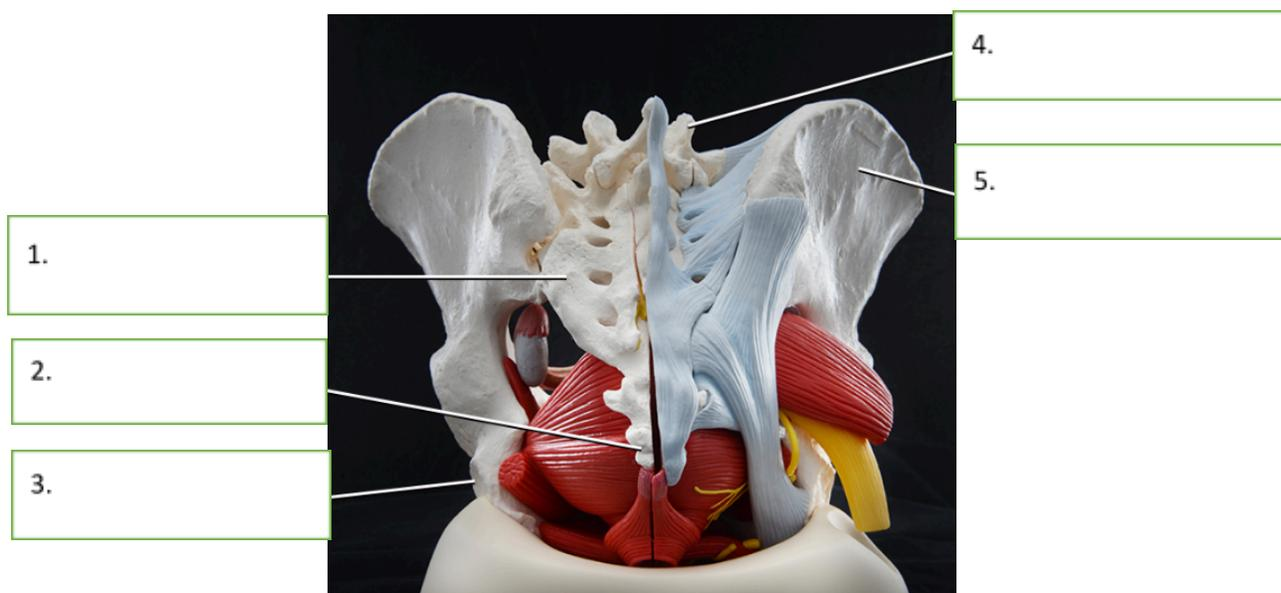

Sacrum

Coccyx

Lumbar vertebra # 5

Ischium

Ilium

**Answer key:**

