This muscle moves the upper arm.



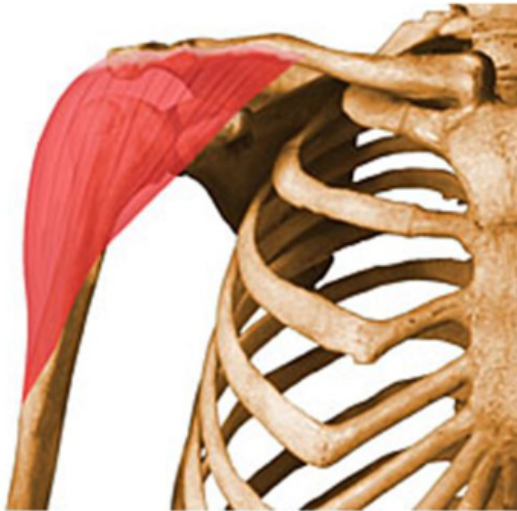

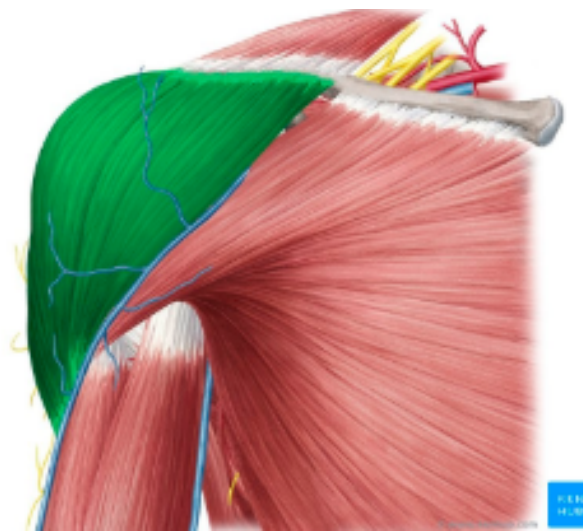

Origin: Acromion process, spine of the scapula, and clavicle.

Insertion: Deltoid tuberosity of the humerus.

Action: Abducts the upper arm, extends the humerus, or flexes the humerus.