Anatomia Músculos MMII

Thigh cross-section at mid-shaft



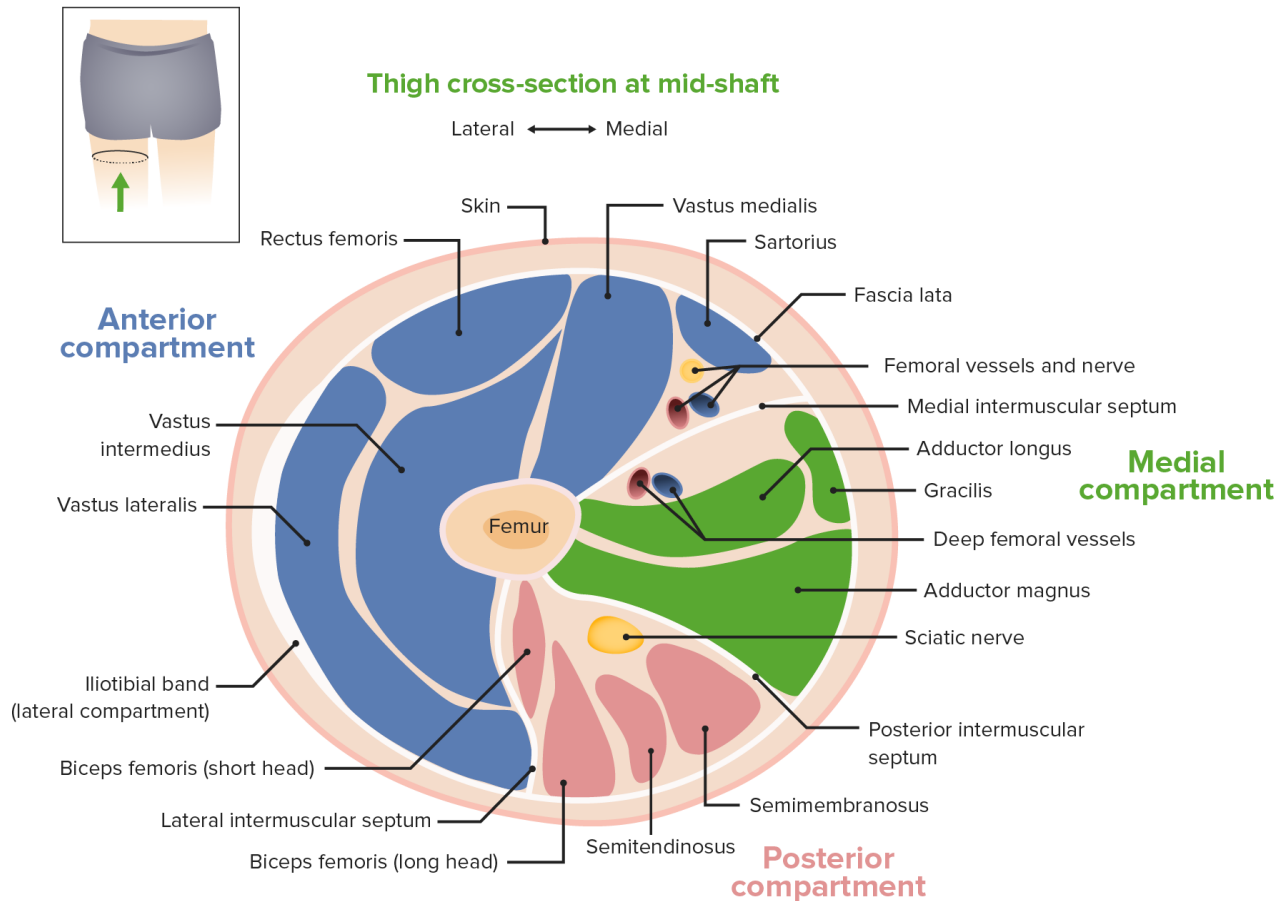

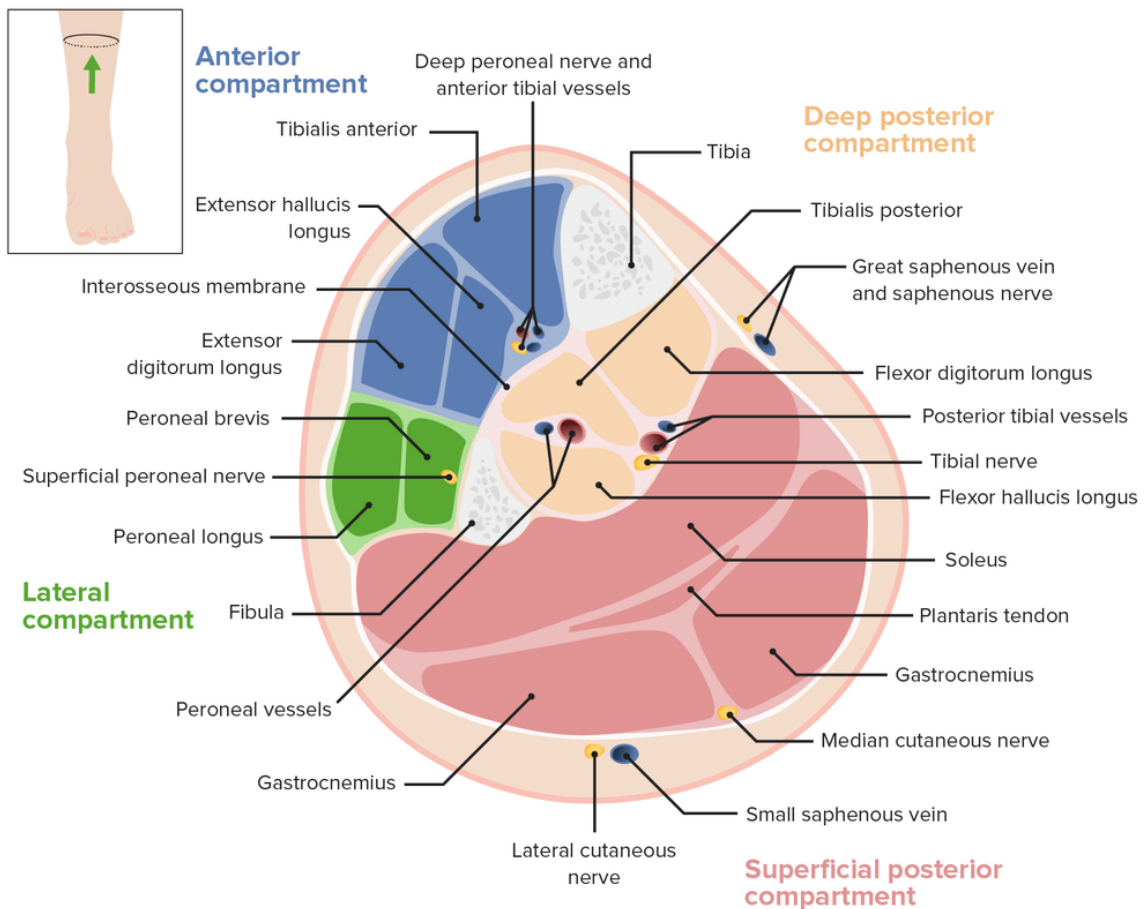

OBS: Peroneal = Fibular

Anatomia Tornozelo



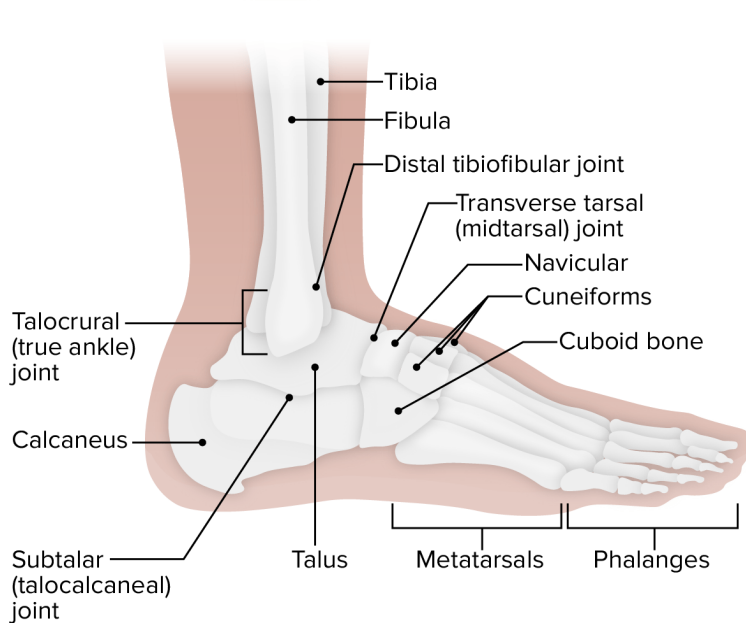

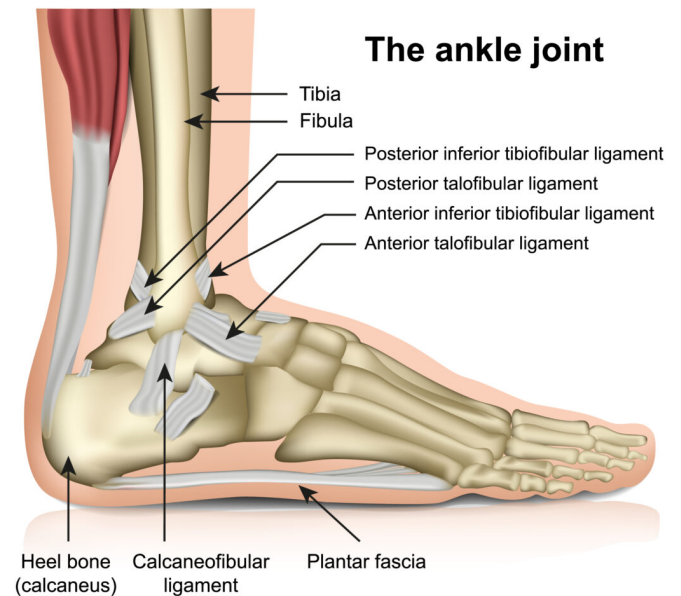

The ankle joint

Anatomia Joelho

Anatomia do joelho



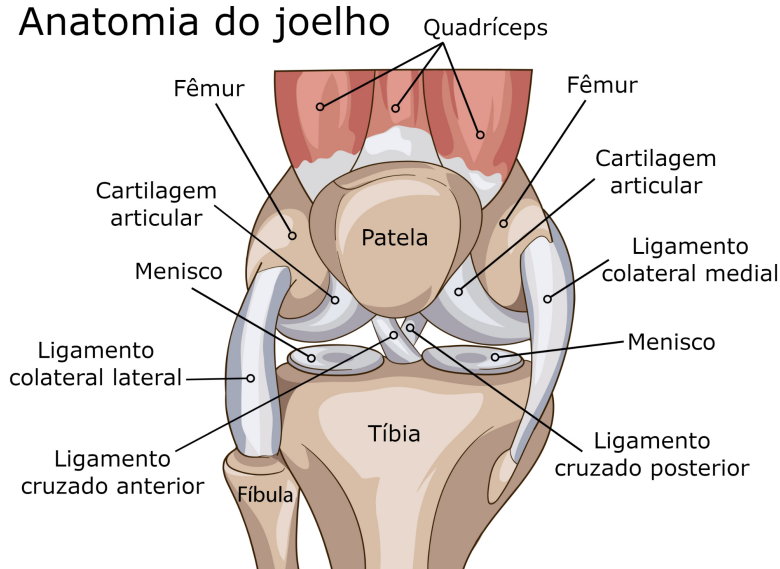

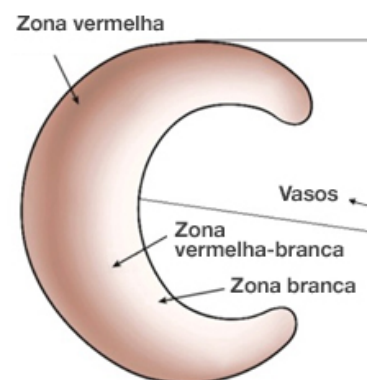

Posterior



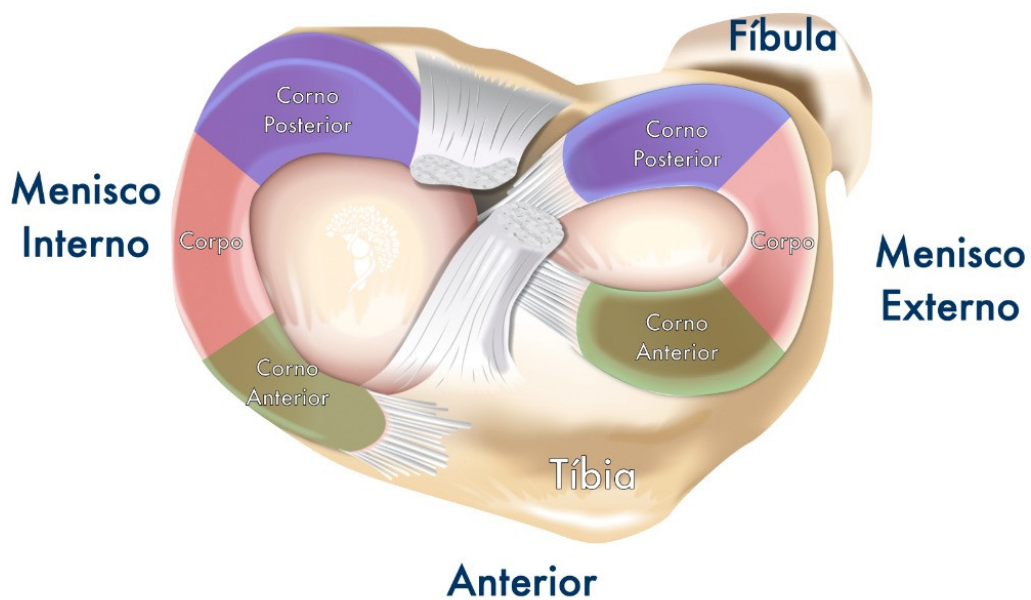

Anterior

Anatomia do Quadril

